The role of dentists in controlling hepatocellular carcinoma in Japan (Review)

YUMIKO NAGAO^{1,2}

¹Department of Public Health, Graduate School of Medicine, Juntendo University, Bunkyo-ku, Tokyo 113-8421; ²Department of Pathology & Microbiology, Faculty of Medicine, Saga University, Saga 849-8501, Japan

Received June 24, 2020; Accepted September 9, 2020

DOI: 10.3892/etm.2020.9545

Abstract. In Japan, the method of treatment for hepatitis is well established due to the high rates of hepatitis C. However, the identification of patients with hepatitis who do not receive appropriate treatment poses a major problem. Some patients with this disease may need to consult with a dentist due to the development of extrahepatic manifestations, such as lichen planus, in the oral cavity. Alternatively, the dentist might discover patients with untreated hepatitis C and hepatitis B during routine dental examination. In such cases, the patient should be referred to a hepatologist for further examinations and treatment. Thus, dentists are required to act as 'gatekeepers of hepatitis'. Furthermore, Japanese dentists need to increase hepatitis B vaccine coverage for infection control. By acting as a 'care coordinator of hepatitis', the dentist will be able to contribute to the eradication of liver cancer in Japan, thereby eliminating the discrimination and prejudice against patients with hepatitis. Dentists need to have a deep understanding of liver disease from the viewpoints of both nosocomial infection control and treatment of oral diseases.

Contents

- 1. Introduction
- 2. Dental care and viral hepatitis
- 3. Oral lichen planus and hepatitis C virus
- 4. Efforts to identify untreated hepatitis patients in the dental clinic
- 5. Conclusion

Correspondence to: Professor Yumiko Nagao, Department of Public Health, Graduate School of Medicine, Juntendo University, 2-1-1 Hongo, Bunkyo-ku, Tokyo 113-8421, Japan E-mail: y.nagao.qd@juntendo.ac.jp

Abbreviations: OLP, Oral lichen planus; HCV, hepatitis C virus; HBV, hepatitis B virus; Anti-HBc, hepatitis B core antibody; HCC, hepatocellular carcinoma; IFN, interferon; DAA, direct-acting antivirals; SVR, sustained virologic response

Key words: dentist, lichen planus, hepatitis B virus, hepatitis C virus, hepatocellular carcinoma

1. Introduction

According to the World Health Organization (WHO), the number of hepatitis B virus (HBV) and hepatitis C virus (HCV) infections worldwide in 2015 was 257 million and 71 million, respectively (1,2). It is predicted that the number of patients who develop complications such as liver cirrhosis and hepatocellular carcinoma (HCC), due to persistent infections with HBV and HCV, will peak in 2030-2035. Thus, the goal is to diagnose 90% and treat 80% of the HBV and HCV patients by 2030 in order to eliminate this disease (3). HCC, which accounts for the majority of primary liver cancers, is one of the most common cancers worldwide and a leading cause of cancer-related death (4). HCC rates are the highest in East and South-East Asia and Northern and Western Africa and lowest in South-Central Asia and Northern, Central, and Eastern Europe (4). Furthermore, HCC is the leading cause of death in patients with HCV infection (5,6). Approximately 80% of HCCs result from infections with HBV and HCV in Japan (7-10). Hepatitis C and its complications are the leading causes of HCC.

An interferon (IFN)-free oral agent called direct antiviral agent (DAA) is the first choice of treatment for effectively eliminating HCV (11). DAA treatment has enabled many patients to achieve sustained virologic response (SVR) with few side effects (12-15). In addition, it reduces the incidence of chronic hepatitis C (16) and HCC (17), and mortality (18). Only nine countries (Australia, France, Iceland, Italy, Japan, South Korea, Spain, Switzerland, and the United Kingdom) are on track toward eliminating HCV by 2030, based on their current rates of diagnosis and treatment (19). Nucleotide analog therapy suppresses HBV replication (20), and leads to a reduction in both cirrhosis decompensation and HCC (21-23).

However, it is estimated that approximately 3 million people are infected with HBV and HCV in Japan; moreover, approximately 780,000 people have latent infections without their knowledge. Among the HCV-infected people, an estimated 470,000 people visit medical institutions, 300,000 people are unaware of the fact that they are infected, and 250,000 to 750,000 people are aware of the infection but not receiving treatment in the country (24). In order to eradicate HCC, it is necessary to improve the examination rate of the hepatitis virus and encourage infected patients to receive treatment.

However, discrimination and prejudice against people infected with hepatitis virus exist. A national survey involving

1,705 people with viral hepatitis revealed that dental clinics were the most common places for discrimination against infected patients (25). In a previous study, we reported the prevalence of prejudice and discrimination among HBV/HCV-infected individuals; of the 69 patients with viral liver disease, 76.8% revealed a psychological burden and 20.3% experienced prejudice and discrimination by healthcare workers (26). Prejudice was most prevalent within the dental clinic setting (50%). The presence or absence of prejudice experienced by the patient from a healthcare worker was found to be significantly associated with the psychological burden (P=0.0255).

2. Dental care and viral hepatitis

The dental clinic is often visited by patients with underlying diseases. In Japan, the number of elderly patients who undergo dental examination is increasing with the increase in age, and at least one in three patients who undergo dental examinations is over 65 years old (27). Furthermore, a significant number of patients with HCV infection in Japan are over the age of 65 (28), and a large proportion of them present with complications such as cirrhosis or HCC (29).

Dentists need to have in-depth knowledge about liver disease from the viewpoints of both nosocomial infection control and treatment of oral diseases. Dentists often come in contact with the patient's saliva and blood. Unlike a general medical office, a dental office is often polluted by suspended matter from teeth and prostheses. In addition, dentists frequently have accidents due to punctures from sharp dental instruments and injection needles; 70.3% of dentists and 77.2% of dental hygienists and assistants are reported to have been exposed to needle stick injuries in Japan (30). Dentists are known to have significantly higher HBV infection rates than other healthcare workers (31). According to the results of our survey in 2007, the positive rates of hepatitis B core antibody (anti-HBc) among Japanese dentists increased with age (85.7% in their 60s and 100% in their 70s; average rate, 12.1%) (32). The coverage of the hepatitis B vaccine was only 48.2%, and 25.4% of those who did not receive the vaccine were positive for anti-HBc (32). These findings indicate that dentists may be routinely exposed to HBV.

In 2017, an online survey involving members of the Japanese Society of Dental Practice Administration found that 26.8% of dentists were not vaccinated against hepatitis B (33). Statistical analyses showed that male dentists had significantly higher scores for risk behavior of infection control (P=0.002) and knowledge deficit scores of hepatitis (P=0.031) than female dentists. Furthermore, general dentists had significantly higher risk scores for infection control (P<0.001) and knowledge deficit scores (P=0.014) than those working in university hospitals.

Pakistan (34), Poland (35), India (36), and Iran (37) have reported the knowledge and attitudes about hepatitis virus among dentists. In Poland, a survey of 192 dentists revealed that a relatively high percentage (25%) refused to provide services to infected patients with HBV, HCV and HIV due to concerns about their health (35). A cross-sectional study conducted in India to assess the knowledge and awareness about HCV among dental health-care professionals found a statistically significant association between mean knowledge scores and gender, education level, and experience (36). A

cross-sectional study from Iran showed that the knowledge, attitudes, and practices (KAP) of dentists with regard to HBV, HCV, and HIV were influenced by their age, work experience, and year of graduation (37). Dentists less than 30 years of age, longer work experience, and those who graduated after 2006 displayed superior knowledge and attitude.

It is impossible to detect the presence or absence of infectious diseases in all patients in a general dental practice. Therefore, it is important for the dentist to obtain detailed and accurate medical histories from patients and take appropriate precautions. We have previously reported that only 59.8% of patients with viral liver disease self-disclose their infection at the dental clinic (38). The most common reason for not disclosing was because the dentist did not enquire about the condition of the liver. It is vital to pay attention to bleeding tendencies associated with liver cirrhosis (39), drug administration, and hypoalbuminemia (40,41) while providing dental treatment to patients with liver disease.

3. Oral lichen planus and hepatitis C virus

Oral lichen planus (OLP) is a T-cell mediated chronic inflammatory mucosal disorder with different clinical characteristics, and can be classified into six types as follows: Reticular, popular, plaque, atrophic, erosive, and bullous (42). It occurs predominantly in adults over 40 years of age, and is characterized by the presence of long-term, painful areas on the oral mucous membrane (Fig. 1).

HCV has been shown to affect many tissues other than the liver (43-46). The HCV-related extrahepatic manifestations include renal disease (such as mixed cryoglobulinemia and membrane proliferative glomerulonephritis), metabolic dysfunction (such as cardiovascular disease and type 2 diabetes), lymphoma (non-Hodgkin's lymphoma), skin and membrane disease (such as porphyria cutanea tarda and lichen planus), thyroid disease (such as Hashimoto's thyroiditis and Grave's disease), and autoimmune diseases (Sjögren's syndrome). Studies have revealed that 38-76% of patients with chronic HCV infection develop at least one extrahepatic manifestation during the course of the disease (47-49).

Of the many extrahepatic manifestations, OLP (50,51), Sjögren's syndrome (52-54), and oral cancer (55,56) have been associated with HCV (57,58). The results of four meta-analysis showed that patients with HCV infection were 2.8-6.1 times more likely to develop OLP compared to controls (59-62). Furthermore, HCV-positive OLP patients might be at a higher risk of presenting with malignant transformation (63). The prevalence of HCV infection in patients with OLP varies considerably (range, 4-62%) based on the region; however, it is particularly high (62%) in Japan (50).

In a previous study, we showed the histopathological disappearance of OLP when HCV was eliminated by IFN therapy (64). On the other hand, IFN therapy may trigger the onset of OLP (65-67) or sometimes act as an aggravating factor (66,68,69). Recent studies have demonstrated improvements in OLP after the elimination of HCV via DAA treatment (70-75). Su *et al* (76) reported that patients with chronic HCV infection had a significantly higher risk of oral cancer than patients without HCV infection, and that antiviral therapy with pegylated IFN (PegIFN)/ribavirin (RBV) significantly reduced the risk of oral cancer. In addition to OLP and

Report	Area (prefecture)	Method	Subjects	Investigation period	(Refs.)
One	Fukuoka	Retrospective study	Patients visiting T Dental Clinic in Fukuoka prefecture	1 year and 9 months	74
Two	Yamaguchi and Shimane	Prospective study	Patients visiting 12 medical institutions consisting of 11 dental clinics in the Yamaguchi prefecture and one oral and maxillofacial surgery center in the Shimane prefecture	3 months	88
Three	Ehime	Prospective study	Patients visiting 35 dental clinics in Ehime	3 months	89

prefecture

Table I. Characteristics of the studies where the examination and treatment of liver disease were recommended by a dentist.

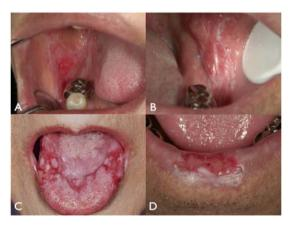

Figure 1. Clinical appearance of oral lichen planus (A, right buccal mucosa; B, left buccal mucosa; C, tongue; and D, lower lip) in patients at Saga University Hospital, Japan. White lace-like (reticular) lesions and erosions were observed on the buccal mucosae (A and B) of a patient with fatty liver and diabetes mellitus. Severe erosions with symptoms of contact pain on the tongue (C) of a patient with HCV-related liver cirrhosis and HCC, and erosion on lower lip (D) of a patient with chronic hepatitis C. HCV, hepatitis C virus; HCC, hepatocellular carcinoma.

oral cancer, SVR leads to substantial reductions in extrahepatic manifestations such as cryoglobulinemia vasculitis, malignant B-cell lymphoproliferative diseases, insulin resistance, diabetes, mixed cryoglobulinemia, and glomerulonephritis (77,78).

The detection and proliferation of HCV in oral tissues, including the normal oral mucosa and those affected by OLP and oral cancer, have been reported previously (79-81). However, virus detection is not a direct factor in the development of OLP. The onset of OLP due to HCV depends on three factors: Viral (82-85), host (86), and drugs (69,70).

4. Efforts to identify untreated hepatitis patients through dentistry

In Japan, various measures have been taken to improve the coverage rate of the hepatitis virus test. According to the

Basic Guidelines on Hepatitis Measures, all citizens are required to undergo hepatitis virus testing once in a lifetime. However, the national testing rate for these viruses is only ~60% (87). Despite the increase in the eradication rate of HCV following the introduction of DAAs, issues concerning the establishment of an efficient pick-up and follow-up system for people infected with hepatitis virus remain unsolved. It is challenging to improve the screening rate of the hepatitis virus and build a follow-up system for hepatitis virus-positive persons.

Several untreated hepatitis patients have been identified during routine dental treatment in several parts of Japan in retrospective and prospective studies (Fig. 2 and Table I) (74,88,89).

The identification of untreated hepatitis through dentistry. Ninety new patients who visited the T Dental Clinic in Fukuoka prefecture from May 2015 to February 2017 for the treatment of oral mucosal diseases (average age, $68.9 \text{ years} \pm 13.1 \text{ years}$) were included in a retrospective study (74). The main oral diseases were OLP (39 cases), leukoplakia (7 cases), head and neck cancer (4 cases), oral candidiasis (8 cases) Sjögren's syndrome (4 cases), and taste disorders (3 cases). Fifty-one (56.7%) of the 90 subjects were referred to a hepatologist or a family doctor, by an oral surgeon, to evaluate the liver disease for the presence or absence of HCV or HBV infection. The prevalence of anti-HCV was 29.4% (15/51). The oral surgeon was able to encourage 12 (80%) out of 15 anti-HCV-positive patients to undergo treatment for hepatitis. All patients with HCV infection (and OLP-complications) who received DAA treatment following referral from a dental clinic achieved SVR. In Japan, general dentists do not perform blood tests due to issues with medical insurance. Nonetheless, dentists can detect untreated viral hepatitis patients among those with oral mucosal diseases or a history of hepatitis in cooperation with the medical doctors.

A prospective study that encourages the identification of patients with untreated hepatitis through dentistry.

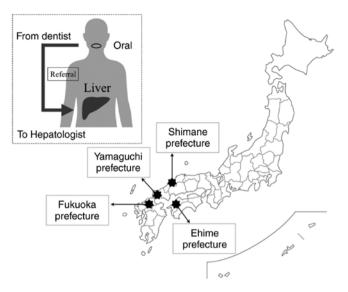

Figure 2. The research areas where the examination and treatment of liver disease were recommended by a dentist. Dentists promoted the examination and treatment of hepatitis virus infection among patients who visited the dental clinics in the prefectures (black stars on the map). Each of the three studies was conducted after approval by the Ethics Committee (74,88,89). A study conducted in four prefectures in Japan (Fukuoka prefecture, Yamaguchi prefecture, Shimane prefecture, and Ehime prefecture) and comprising 48 medical institutions reported that the dentist serves the role of a gatekeeper for the treatment of a number of liver diseases.

We conducted prospective studies to determine whether a general dentist could recommend hepatitis testing to patients who visited a dental clinic (88,89). Twelve clinics (n=5,091 patients), including 11 dental clinics in Yamaguchi prefecture and one institution for oral surgery in a hospital in Shimane prefecture, were included in the study by the end of October 2017 (88). The number of patients who visited a dentist, the number of HCV-and HBV-infected patients, the number of OLP patients, the rate of HCV infection in OLP patients, and the number of patients referred to a family doctor for consultation regarding liver diseases over a period of 3 months were recorded. Consequently, 73% of OLP patients were encouraged to undergo examinations for liver disease and hepatitis virus infection. One patient was referred to the medical department for untreated liver disease and achieved SVR with DAA treatment.

In the same clinical study conducted at 35 dental clinics in the Ehime prefecture (n=19,077 patients), 42 OLP, 69 HCV-infected, and 76-HBV-infected patients were identified over the 3-month period (89); 66.7% of the OLP patients were recommended to undergo tests for liver disease and 47.6% of the OLP patients were identified with the disease. HCV-related liver disease was the most common finding (70%), and 78.6% of the patients had persistent HCV infection (P=0.0287). Currently, general dentists are educating their patients about hepatitis, and are promoting the referral of untreated hepatitis patients to hepatologists in the Ehime prefecture.

5. Conclusions

Oral lesions are known to be associated with liver disease. Thus, the dentist is expected to play a role as a 'gatekeeper of hepatitis'. The promotion of the examination and treatment of HBV and HCV infections by dentists aids in providing appropriate treatment for the oral condition and in the reduction of the incidence of liver cancer. If the number of people infected with hepatitis virus decreases, the problems of discrimination and prejudice will be resolved. Thus, in-depth knowledge about hepatitis By the dentist and strong cooperation with the medical department are required to promote these activities. In order to increase the knowledge about hepatitis and the number of HB vaccinations among dentists, it is necessary to conduct workshops on the prevention of nosocomial infections, which should be attended by dentists. Since April 2018, only those medical institutions that meet the standards that stipulate nosocomial infection control are permitted to calculate a new basic medical examination fee in Japan. If the criteria are not met, the method of subtraction is adopted. The standard requirements are as follows: i) the establishment of an adequate system for the replacement of each patient and the cleaning and sterilization of the dental equipment using dedicated tools; ii) the establishment of a system to support the dental treatment for patients with infectious diseases; iii) the presence of at least one full-time dentist who can regularly attend the outpatient training for infection prevention measures every four years; iv) the provision of in-hospital training, such as standard preventive measures for the prevention of nosocomial infections, for employees; v) the provision of information about the measures that need to be taken to prevent nosocomial infection in the hospital; and vi) The submission of a report about the implementation status of nosocomial infection control to the directors of the Regional Bureau Health and Welfare, once a year.

In Japan, the Dental National Health Association to which dentists and their employees participate has a 'Hepatitis B Vaccination Subsidy Program' that subsidizes the cost of HB vaccination. In order to increase the number of HB vaccinations for dentists, this grant system should be widely announced.

The structure of dental illness in Japan has changed drastically due to improvements in oral hygiene and the aging population; hence, there is an increasing need for dental care depending on the patient's condition. Dentists must disseminate interventions by acting as coordinators for HCV infection.

Acknowledgements

Not applicable.

Funding

The current study was supported in part by a Grant-in-Aid for Scientific Research (C) (grant no. 17K12012) from the Ministry of Education, Culture, Sports, Science and Technology of Japan.

Availability of data and materials

Not applicable.

Authors' contributions

YN conceived and designed the review, analyzed the relevant literature and wrote the manuscript. YN critically revised the

manuscript and produced the figures. The author read and approved the final manuscript.

Ethics approval and consent to participate

Not applicable.

Patient consent for publication

Informed consent for publication of the images was obtained from the patient.

Competing interests

The author declares that they have no competing interests.

References

- 1. WHO: Hepatitis B Fact sheet July 2019. http://www.who. int/mediacentre/factsheets/fs204/en/.
- 2. WHO: Hepatitis C Fact sheet July 2019. http://www.who. int/mediacentre/factsheets/fs164/en/.
- WHO. Global Health Sector Strategies on Viral Hepatitis, 2016-2021. http://apps.who.int/gb/ebwha/pdf_files/WHA69/A69_32-en.pdf? ua=1.

 4. Torre LA, Bray F, Siegel RL, Ferlay J, Lortet-Tieulent J and
- Jemal A: Global cancer statistics, 2012. CA Cancer J Clin 65: 87-108, 2015.
- 5. Simonetti RG, Cammà C, Fiorello F, Cottone M, Rapicetta M, Marino L, Fiorentino G, Craxì A, Ciccaglione A, Giuseppetti R, et al: Hepatitis C virus infection as a risk factor for hepatocellular carcinoma in patients with cirrhosis. A case-control study. Ann Intern Med 116: 97-102, 1992.
- 6. El-Serag HB. Epidemiology of viral hepatitis and hepatocellular carcinoma. Gastroenterology 142: 1264-1273.e1, 2012.
- Umemura T, Ichijo T, Yoshizawa K, Tanaka E and Kiyosawa K: Epidemiology of hepatocellular carcinoma in Japan. J Gastroenterol 44 (Suppl 19): 102-107, 2009.

 8. Omata M, Kanda T, Wei L, Yu ML, Chuang WL, Ibrahim A, Lesmana CR, Sollano J, Kumar M, Jindal A, Sharma BC, et al:
- APASL consensus statements and recommendations for hepatitis C prevention, epidemiology, and laboratory testing. Hepatol Int 10: 681-701, 2016.
- Tanaka J, Akita T, Ohisa M, Sakamune K, Ko K, Uchida S and Satake M: Trends in the total numbers of HBV and HCV carriers in Japan from 2000 to 2011. J Viral Hepat 25: 363-372, 2018.
- 10. Tanaka J, Akita T, Ko K, Miura Y and Satake M: Countermeasures against viral hepatitis B and C in Japan: An epidemiological point of view. Hepatol Res 49: 990-1002, 2019.
- 11. Drafting Committee for Hepatitis Management Guidelines, the Japan Society of Hepatology: Japan Society of Hepatology guidelines for the management of hepatitis C virus infection: 2019 update. Hepatol Res 50: 791-816, 2020.
- 12. Omata M, Nishiguchi S, Ueno Y, Mochizuki H, Izumi N, Ikeda F, Toyoda H, Yokosuka O, Nirei K, Genda T, et al: Sofosbuvir plus ribavirin in Japanese patients with chronic genotype 2 HCV infection: An open-label, phase 3 trial. J Viral Hepat 21: 762-768,
- 13. Kumada H, Suzuki Y, Ikeda K, Toyota J, Karino Y, Chayama K, Kawakami Y, Ido A, Yamamoto K, Takaguchi K, et al: Daclatasvir plus asunaprevir for chronic HCV genotype 1b infection. Hepatology 59: 2083-2091, 2014.
- 14. Mizokami M, Yokosuka O, Takehara T, Sakamoto N, Korenaga M, Mochizuki H, Nakane K, Enomoto H, Ikeda F, Yanase M, et al: Ledipasvir and sofosbuvir fixed-dose combination with and without ribavirin for 12 weeks in treatment-naive and previously treated Japanese patients with genotype 1 hepatitis C: An open-label, randomised, phase 3 trial. Lancet Infect Dis 15: 645-653, 2015.
- Chayama K, Suzuki F, Karino Y, Kawakami Y, Sato K, Atarashi T, Naganuma A, Watanabe T, Eguchi Y, Yoshiji H, et al: Efficacy and safety of glecaprevir/pibrentasvir in Japanese patients with chronic genotype 1 hepatitis C virus infection with and without cirrhosis. J Gastroenterol 53: 557-565, 2018.

- 16. Juanbeltz R, Pérez-García A, Aguinaga A, Martínez-Baz I, Casado I, Burgui C, Goñi-Esarte S, Repáraz J, Zozaya JM, San Miguel R, et al: Progress in the elimination of hepatitis C virus infection: A population-based cohort study in Spain. PLoS One 13: e0208554, 2018.
- 17. Calvaruso V, Cabibbo G, Cacciola I, Petta S, Madonia S, Bellia A, Tinè F, Distefano M, Licata A, Giannitrapani L, et al: Incidence of hepatocellular carcinoma in patients with HCV-associated cirrhosis treated with direct-acting antiviral
- agents. Gastroenterology 155: 411-421.e4, 2018.

 18. Carrat F, Fontaine H, Dorival C, Simony M, Diallo A, Hezode C, De Ledinghen V, Larrey D, Haour G, Bronowicki JP, et al: Clinical outcomes in patients with chronic hepatitis C after direct-acting antiviral treatment: A prospective cohort study. Lancet 393: 1453-1464, 2019.
- 19. Razavi H, Sanchez Gonzalez Y, Yuen C and Cornberg M: Global timing of hepatitis C virus elimination in high-income countries. Liver Int 40: 522-529, 2020.
- 20. Aghemo A, Lampertico P and Colombo M: Assessing long-term treatment efficacy in chronic hepatitis B and C: Between evidence and common sense. J Hepatol 57: 1326-1335, 2012.
- 21. Liaw YF, Sung JJ, Chow WC, Farrell G, Lee CZ, Yuen H, Tanwandee T, Tao QM, Shue K, Keene ON, et al: Lamivudine for patients with chronic hepatitis B and advanced liver disease. N Engl J Med 351: 1521-1531, 2004.
- 22. Chang TT, Gish RG, de Man R, Gadano A, Sollano J, Chao YC, Lok AS, Han KH, Goodman Z, Zhu J, et al: A comparison of entecavir and lamivudine for HBeAg-positive chronic hepatitis B. N Engl J Med 354: 1001-1010, 2006.
- 23. European Association for the Study of the Liver. Electronic address: easloffice@easloffice.eu; European Association for the Study of the Liver: EASL 2017 Clinical Practice Guidelines on the management of hepatitis B virus infection. J Hepatol 67: 370-398, 2017.
- 24. Tanaka J: Ministry of Health, Labor and Welfare 13th Council for Promotion of Measures against Hepatitis, 2015 (In Japanese) https://http://www.mhlw.go.jp/stf/shingi2/0000075691.html.
- 25. Tatsuoka S: Ministry of Health, Labor and Welfare, Research project for practical application of medical treatment in the field of diseases such as intractable diseases and cancer (hepatitis-related research field) (In Japanese).
- 26. Nagao Y, Kawahigashi Y, Kimura K, Nobayashi H and Sata M: Awareness survey of prejudice and discrimination in hepatitis B and C virus-infected individuals. Adv Res Gastroentero Hepatol 7: 6-11, 2017.
- 27. Ministry of Health, Labor and Welfare, Study meeting for improving the quality of dentist 2017 (In Japanese) https://http://www. mhlw.go.jp/file/05-Shingikai-10801000-Iseikyoku-Soumuka/0000165542.pdf.
- 28. Yatsuhashi H: Past, present, and future of viral hepatitis C in
- Japan. Euroasian J Hepatogastroenterol 6: 49-51, 2016. 29. Toyoda H, Kumada T, Takaguchi K, Shimada N and Tanaka J: Changes in hepatitis C virus genotype distribution in Japan. Epidemiol Infect 142: 2624-2628, 2014.
- 30. Kobayashi K: Questionnaire study of needlestick injures and hepatitis B vaccination in general dental practices. Japanese J Environmental Inf 30: 348-353, 2015 (In Japanese).
- 31. Olubuyide IO, Ola SO, Aliyu B, Dosumu OO, Arotiba JT, Olaleye OA, Odaibo GN, Odemuyiwa SO and Olawuyi F: Hepatitis B and C in doctors and dentists in Nigeria. QJM 90: 417-422, 1997.
- 32. Nagao Y, Matsuoka H, Kawaguchi T, Ide T and Sata M: HBV and HCV infection in Japanese dental care workers. Int J Mol Med 21: 791-799, 2008.
- 33. Nagao Y, Ozaki T, Kawaguchi A, Chiba I, Harada K, Saito T and Shiratsuchi S: Survey of dental health care workers regarding their knowledge of viral liver disease and prevention of its transmission, using an online questionnaire. Adv Res Gastroentero Hepatol 10: 95-108, 2018.
- 34. Ali A, Khan S, Malik SM, Haris Igbal M and Aadil M: Comparison of knowledge and attitudes regarding hepatitis B among healthcare professionals in Pakistan. Cureus 9: e1049, 2017.
- 35. Garus-Pakowska A, Górajski M and Szatko F: Knowledge and attitudes of dentists with respect to the risks of blood-borne pathogens-A cross-sectional study in Poland. Int J Environ Res Public Health 14: 69, 2017.
- 36. Gambhir RS, Kumar M, Singh G, Singh A, Kaur A and Hepatitis C: Knowledge and awareness of private dental practitioners of a tricity in India. J Educ Health Promot 7: 7, 2018.

- 37. Rostamzadeh M, Afkhamzadeh A, Afrooz S, Mohamadi K and Rasouli MA: Dentists' knowledge, attitudes and practices regarding Hepatitis B and C and HIV/AIDS in Sanandaj, Iran. BMC Oral Health 18: 220, 2018.
- 38. Nagao Y, Kawaguchi T, Ide T and Sata M: HCV or HBV infection self-disclosure to dentists. Kansenshogaku Zasshi 82: 213-219, 2008 (In Japanese).
- 39. Medina JB, Andrade NS, de Paula Eduardo F, Bezinelli L, Franco JB, Gallottini M, Braz-Silva PH and Ortega KL: Bleeding during and after dental extractions in patients with liver cirrhosis. Int J Oral Maxillofac Surg 47: 1543-1549, 2018.
- Glassman P, Wong C and Gish R: A review of liver transplantation for the dentist and guidelines for dental management. Spec Care Dentist 13: 74-80, 1993.
- 41. Brigo S, Mancuso E and Pellicano R: Dentistry and oral and maxillofacial surgery in the patient with liver disease: Key messages for clinical practice. Minerva Stomatol 68: 192-199, 2019.
- Andreasen JO: Oral lichen planus. 1. A clinical evaluation of 115 cases. Oral Surg Oral Med Oral Pathol 25: 31-42, 1968.
 Pawlotsky JM, Ben Yahia M, Andre C, Voisin MC, Intrator L,
- 43. Pawlotsky JM, Ben Yahia M, Andre C, Voisin MC, Intrator L, Roudot-Thoraval F, Deforges L, Duvoux C, Zafrani ES, Duval J, et al: Immunological disorders in C virus chronic active hepatitis: A prospective case-control study. Hepatology 19: 841-848, 1994.
- 44. El-Serag HB, Hampel H, Yeh C and Rabeneck L: Extrahepatic manifestations of hepatitis C among United States male veterans. Hepatology 36: 1439-1445, 2002.
- 45. Negro F, Forton D, Craxì A, Sulkowski MS, Feld JJ and Manns MP: Extrahepatic morbidity and mortality of chronic hepatitis C. Gastroenterology 149: 1345-1360, 2015.
- 46. Ferri C, Ramos-Casals M, Zignego AL, Arcaini L, Roccatello D, Antonelli A, Saadoun D, Desbois AC, Sebastiani M, Casato M, et al: International diagnostic guidelines for patients with HCV-related extrahepatic manifestations. A multidisciplinary expert statement. Autoimmun Rev 15: 1145-1160, 2016.
- Cacoub P, Poynard T, Ghillani P, Charlotte F, Olivi M, Piette JC and Opolon P: Extrahepatic manifestations of chronic hepatitis C. MULTIVIRC Group. Multidepartment Virus C. Arthritis Rheum 42: 2204-2212, 1999.
- 48. Cacoub P, Renou C, Rosenthal E, Cohen P, Loury I, Loustaud-Ratti V, Yamamoto AM, Camproux AC, Hausfater P, Musset L, et al: Extrahepatic manifestations associated with hepatitis C virus infection. A prospective multicenter study of 321 patients. The GERMIVIC. Groupe d'Etude et de Recherche en Medecine Interne et Maladies Infectieuses sur le Virus de l'Hepatite C. Medicine (Baltimore) 79: 47-56, 2000.
- 49. Stefanova-Petrova DV, Tzvetanska AH, Naumova EJ, Mihailova AP, Hadjiev EA, Dikova RP, Vukov MI and Tchernev KG: Chronic hepatitis C virus infection: Prevalence of extrahepatic manifestations and association with cryoglobulinemia in Bulgarian patients. World J Gastroenterol 13: 6518-6528, 2007.
- Nagao Y, Sata M, Tanikawa K, Itoh K and Kameyama T: Lichen planus and hepatitis C virus in the northern Kyushu region of Japan. Eur J Clin Invest 25: 910-914, 1995.
- Carrozzo M, Gandolfo S, Carbone M, Colombatto P, Broccoletti R, Garzino-Demo P and Ghisetti V: Hepatitis C virus infection in Italian patients with oral lichen planus: A prospective case-control study. J Oral Pathol Med 25: 527-533, 1996.
- Haddad J, Deny P, Munz-Gotheil C, Ambrosini JC, Trinchet JC, Pateron D, Mal F, Callard P and Beaugrand M: Lymphocytic sialadenitis of Sjögren's syndrome associated with chronic hepatitis C virus liver disease. Lancet 339: 321-323, 1992.
 Koike K, Moriya K, Ishibashi K, Yotsuyanagi H, Shintani Y,
- 53. Koike K, Moriya K, Ishibashi K, Yotsuyanagi H, Shintani Y, Fujie H, Kurokawa K, Matsuura Y and Miyamura T: Sialadenitis histologically resembling Sjögren syndrome in mice transgenic for hepatitis C virus envelope genes. Proc Natl Acad Sci USA 94: 233-236, 1997.
- 54. Nagao Y, Hanada S, Shishido S, Ide T, Kumashiro R, Ueno T and Sata M: Incidence of Sjögren's syndrome in Japanese patients with hepatitis C virus infection. J Gastroenterol Hepatol 18: 258-266, 2003.
- 55. Nagao Y, Sata M, Tanikawa K, Itoh K and Kameyama T: High prevalence of hepatitis C virus antibody and RNA in patients with oral cancer. J Oral Pathol Med 24: 354-360, 1995.
- Mahale P, Sturgis EM, Tweardy DJ, Ariza-Heredia EJ and Torres HA: Association between hepatitis C virus and head and neck cancers. J Natl Cancer Inst 108: djw035, 2016.
- 57. Nagao Y and Sata M: Hepatitis C virus and lichen planus. J Gastroenterol Hepatol 19: 1101-1113, 2004.

- 58. Carrozzo M: Oral diseases associated with hepatitis C virus infection. Part 2: Lichen planus and other diseases. Oral Dis 14: 217-228, 2008.
- Shengyuan L, Songpo Y, Wen W, Wenjing T, Haitao Z and Binyou W: Hepatitis C virus and lichen planus: A reciprocal association determined by a meta-analysis. Arch Dermatol 145: 1040-1047, 2009.
- 60. Lodi G, Pellicano R and Carrozzo M: Hepatitis C virus infection and lichen planus: A systematic review with meta-analysis. Oral Dis 16: 601-612, 2010.
- 61. Petti S, Rabiei M, De Luca M and Scully C: The magnitude of the association between hepatitis C virus infection and oral lichen planus: Meta-analysis and case control study. Odontology 99: 168-178, 2011.
- 62. Alaizari NA, Al-Maweri SA, Al-Shamiri HM, Tarakji B and Shugaa-Addin B: Hepatitis C virus infections in oral lichen planus: A systematic review and meta-analysis. Aust Dent J 61: 282-287, 2016.
- 63. Gandolfo S, Richiardi L, Carrozzo M, Broccoletti R, Carbone M, Pagano M, Vestita C, Rosso S and Merletti F: Risk of oral squamous cell carcinoma in 402 patients with oral lichen planus: A follow-up study in an Italian population. Oral Oncol 40: 77-83, 2004.
- 64. Nagao Y, Sata M, Suzuki H, Kameyama T and Ueno T: Histological improvement of oral lichen planus in patients with chronic hepatitis C treated with interferon. Gastroenterology 117: 283-284, 1999.
- 65. Núñez M, Miralles ES, de las Heras ME and Ledo A: Appearance of oral erosive lichen planus during interferon alfa-2a therapy for chronic active hepatitis C. J Dermatol 22: 461-462, 1995.
- 66. Nagao Y, Sata M, Ide T, Suzuki H, Tanikawa K, Itoh K and Kameyama T: Development and exacerbation of oral lichen planus during and after interferon therapy for hepatitis C. Eur J Clin Invest 26: 1171-1174, 1996.
- 67. Varela P, Areias J, Mota F, Canelhas A and Sanches M: Oral lichen planus induced by interferon-alpha-N1 in a patient with hepatitis C. Int J Dermatol 39: 239-240, 2000.
 68. Areias J, Velho GC, Cerqueira R, Barbêdo C, Amaral B,
- 68. Areias J, Velho GC, Cerqueira R, Barbêdo C, Amaral B, Sanches M, Massa A and Saraiva AM: Lichen planus and chronic hepatitis C: Exacerbation of the lichen under interferon-alpha-2a therapy. Eur J Gastroenterol Hepatol 8: 825-828, 1996.
- 69. Nagao Y, Kawaguchi T, Ide T, Kumashiro R and Sata M: Exacerbation of oral erosive lichen planus by combination of interferon and ribavirin therapy for chronic hepatitis C. Int J Mol Med 15: 237-241, 2005.
- 70. Nagao Y, Kimura K, Kawahigashi Y and Sata M: Successful treatment of hepatitis C virus-associated oral lichen planus by interferon-free therapy with direct-acting antivirals. Clin Transl Gastroenterol 7: e179, 2016.
- 71. Misaka K, Kishimoto T, Kawahigashi Y, Sata M and Nagao Y: Use of direct-acting antivirals for the treatment of hepatitis C virus-associated oral lichen planus: A case report. Case Rep Gastroenterol 10: 617-622, 2016.
- 72. Nagao Y, Nakasone K, Maeshiro T, Nishida N, Kimura K, Kawahigashi Y, Tanaka Y and Sata M: Successful treatment of oral lichen planus with direct-acting antiviral agents after liver transplantation for hepatitis C virus-associated hepatocellular carcinoma. Case Rep Gastroenterol 11: 701-710, 2017.
- 73. Yoshikawa A, Terashita K, Morikawa K, Matsuda S, Yamamura T, Sarashina K, Nakano S, Kobayashi Y, Sogabe S, Takahashi K, *et al*: Interferon-free therapy with sofosbuvir plus ribavirin for successful treatment of genotype 2 hepatitis C virus with lichen planus: A case report. Clin J Gastroenterol 10: 270-273, 2017.
- 74. Nagao Y and Tsuji M: The discovery through dentistry of potentially HCV-infected Japanese patients and intervention with treatment. Adv Res Gastroentero Hepatol 7: 38-44, 2017.
- 75. Harada K, Nakashima D, Nagao Y, Hidaka I, Sakaida I and Mishima K: Treatment of refractory oral lichen planus using direct antiviral agents in a patient with chronic hepatitis C: A case report. Oral Sci Int 17: 213-217, 2020.
- Su TH, Tseng TC, Liu CJ, Chou SW, Liu CH, Yang HC, Chen PJ, Chen DS, Chen CL and Kao JH: Antiviral therapy against chronic hepatitis C is associated with a reduced risk of oral cancer. Int J Cancer 147: 901-908, 2020.
- 77. Cacoub P, Desbois AC, Comarmond C and Saadoun D: Impact of sustained virological response on the extrahepatic manifestations of chronic hepatitis C: A meta-analysis. Gut 67: 2025-2034, 2018.
- 78. El-Serag HB, Christie IC, Puenpatom A, Castillo D, Kanwal F and Kramer JR: The effects of sustained virological response to direct-acting anti-viral therapy on the risk of extrahepatic manifestations of hepatitis C infection. Aliment Pharmacol Ther 49: 1442-1447, 2019.

- 79. Nagao Y, Kameyama T and Sata M: Hepatitis C virus RNA detection in oral lichen planus tissue. Am J Gastroenterol 93:
- 80. Nagao Y, Sata M, Noguchi S, Seno'o T, Kinoshita M, Kameyama T and Ueno T: Detection of hepatitis C virus RNA in oral lichen planus and oral cancer tissues. Ĵ Oral Pathol Med 29: 259-266, 2000.
- Arrieta JJ, Rodriguez-Inigo E, Casqueiro M, Bartolomé J, Manzarbeitia F, Herrero M, Pardo M and Carreno V: Detection of hepatitis C virus replication by In situ hybridization in epithelial cells of anti-hepatitis C virus-positive patients with and without oral lichen planus. Hepatology 32: 97-103, 2000.
- 82. Nagao Y, Sata M, Itoh K, Tanikawa K and Kameyama T: Quantitative analysis of HCV RNA and genotype in patients with chronic hepatitis C accompanied by oral lichen planus. Eur J Clin Invest 26: 495-498, 1996.
- 83. Lodi G, Carrozzo M, Hallett R, D'Amico E, Piattelli A, Teo CG, Gandolfo S, Carbone M and Porter SR: HCV genotypes in Italian patients with HCV-related oral lichen planus. J Oral Pathol Med 26: 381-384, 1997.
- 84. Sánchez-Pérez J, Moreno-Otero R, Borque MJ, Rios-Buceta L and García-Díez A: Lichen planus and hepatitis C virus infection: A clinical and virologic study. Acta Derm Venereol 78: 305-306, 1998
- 85. Nagao Y and Sata M: A retrospective case-control study of hepatitis C virus infection and oral lichen planus in Japan: Association study with mutations in the core and NS5A region of hepatitis C virus. BMC Gastroenterol 12: 31, 2012.

- 86. Nagao Y, Nishida N, Toyo-Oka L, Kawaguchi A, Amoroso A, Carrozzo M, Sata M, Mizokami M, Tokunaga K and Tanaka Y: Genome-wide association study identifies risk variants for lichen planus in patients with hepatitis C virus infection. Clin Gastroenterol Hepatol 15: 937-944.e5, 2017.
- 87. Kaishima T, Fujii T, Matsuoka T, Sakamune K, Nagashima S, Yamamoto C, Chuon C, et al: Study of the issues of receiving hepatitis screening and the rate of consulting hospitals-The rate of recognized receiving hepatitis screening and that of the unrecognized. Kanzo 57: 634-648, 2016 (In Japanese).
- 88. Nagao Y, Sasaki T, Kuzuyama T, Takasato T, Yoshikawa S, Konishi H, Oka K, Yamaguchi T, Konishi Y, Hanada H, et al: Promotion by dentists of treatment of undiagnosed and untreated HCV-infected patients. Adv Res Gastroentero Hepatol 9: 86-90, 2018.
- 89. Nagao Y, Nishioka S and Koresawa K: Prevalence of viral liver disease and oral lichen planus in patients who visited dental clinics: A study by the Ehime Dental Association. OBM Hepatology Gastroenterology 3: 1-10, 2019.



This work is licensed under a Creative Commons Attribution-NonCommercial-NoDerivatives 4.0 International (CC BY-NC-ND 4.0) License.